NARAHARI VAJRAMMA 01/04/2021 12:37:28

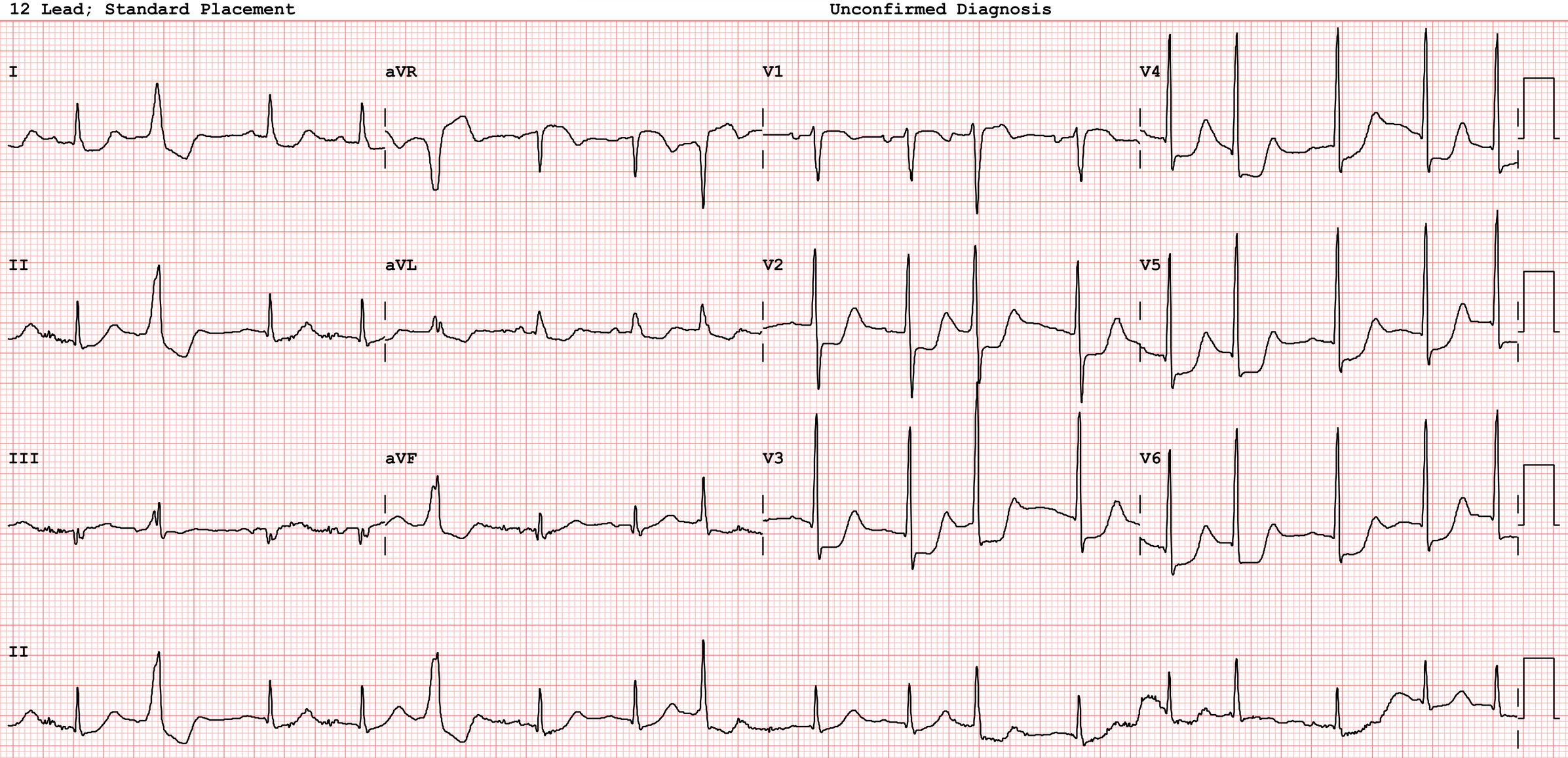
90 Years Female SRINIVASA HEART CENTRE,HNK,WGL.

Rate	99	. SINUS TACHYCARDIA.....rate> 99
RR	606	. MULTIPLE PREMATURE COMPLEXES, VENT & SUPRAVEN.....V and SV complexes w/ short R-R
PR	182	. PROBABLE LEFT ATRIAL ENLARGEMENT.....P >50mS, <-0.10mV V1
QRSD	88	. ABNORMAL R-WAVE PROGRESSION, EARLY TRANSITION.....QRS area>0 in V2
QT	370	. REPOL ABNRM, SEVERE GLOBAL ISCHEMIA (LM/MVD).....STe aVR, STd & Tneg, ant/lat/inf
QTcB	475	
QTcF	437	
--AXIS--		
P	38	
QRS	-8	
T	89	

- ABNORMAL ECG -

>>> Acute Ischemia <<<

12 Lead; Standard Placement Unconfirmed Diagnosis



Device: Speed: 25 mm/sec Limb: 10 mm/mV Chest: 10.0 mm/mV F 60~ 0.15-150 Hz 100B CL P?